

Systematic Review

Open Access



Ureter identification utilizing indocyanine green (ICG) imaging in colorectal surgery: a systematic review of the literature

Zoe Garoufalia, Steven D. Wexner

Department of Colorectal Surgery, Ellen Leifer Shulman and Steven Shulman Digestive Disease Center, Cleveland Clinic Florida, Weston, FL 33331, USA.

Correspondence to: Prof. Steven D. Wexner, Department of Colorectal Surgery, Cleveland Clinic Florida, 2950 Cleveland Clinic Blvd., Weston, FL 33331, USA. E-mail: wexners@ccf.org

How to cite this article: Garoufalia Z, Wexner SD. Ureter identification utilizing indocyanine green (ICG) imaging in colorectal surgery: a systematic review of the literature. *Mini-invasive Surg* 2022;6:51. <https://dx.doi.org/10.20517/2574-1225.2022.60>

Received: 26 Jun 2022 **First Decision:** 3 Aug 2022 **Revised:** 8 Aug 2022 **Accepted:** 16 Aug 2022 **Published:** 1 Sep 2022

Academic Editor: Giulio Belli **Copy Editor:** Jia-Xin Zhang **Production Editor:** Jia-Xin Zhang

Abstract

Aim: To describe the currently available evidence regarding the efficacy and safety of intraureteral indocyanine green (ICG) instillation for ureteral identification in colorectal surgery.

Methods: Systematic search of PubMed and Scopus through May 2022 reported according to PRISMA 2020. Studies reporting treatment of patients < 18 years, with unavailable full-text, reviews, editorials, animal studies, and studies including non-colorectal operations were excluded.

Results: Seven retrospective studies, published between 2020 and 2022, were identified, in which 142 patients (43% females) were evaluated, of which three were undertaken in the USA, two in Japan, and two in India. The most common indications for surgery were cancer in 58 patients (41%) and diverticular disease in 52 patients (36.6%). Most patients involved underwent robotic surgery (70%), while the remaining patients had laparoscopic surgery. The intraoperative ureteral injury was reported in one patient, while adverse effects (mainly transient hematuria) were reported in 10% of the study population (14 patients). The use of intraureteral ICG prolonged surgery by a median of 12.8 minutes.

Conclusion: Intraoperative visualization of ureters using ICG in colorectal surgery is safe and effective, according to the results of this study. However, this technique still bears the potential disadvantages of ureteral catheterization. Research is focusing on future dyes combining the ICG properties with renal excretion to minimize the need for stents. Further comparative studies are needed to reach safe results.



© The Author(s) 2022. **Open Access** This article is licensed under a Creative Commons Attribution 4.0 International License (<https://creativecommons.org/licenses/by/4.0/>), which permits unrestricted use, sharing, adaptation, distribution and reproduction in any medium or format, for any purpose, even commercially, as long as you give appropriate credit to the original author(s) and the source, provide a link to the Creative Commons license, and indicate if changes were made.



Keywords: Ureter identification, indocyanine green (ICG) imaging, colorectal surgery, fluorescence

INTRODUCTION

Ureteral injury is a potentially serious complication of colorectal surgery, with an incidence reaching up to 5%^[1]. A understanding of the anatomy and careful dissection are of paramount importance to avoid such complications.

Ureteral injuries can be devastating. Moreover, 50%-70% of these injuries remain undiagnosed during the index surgery and are found later in the postoperative course, complicating their treatment and subjecting the patient to additional invasive procedures^[1]. Obesity, extensive inflammation or locally advanced malignancies further increase the possibility of ureteral injury.

To help intraoperatively identify ureters, preoperative ureteral stent placement has been employed. Although stents can be palpated during open procedures, minimally invasive techniques with limited haptic feedback are used, but this technique is less reliable. Intraureteral indocyanine green (ICG) instillation to identify the ureters is another option, especially in the minimally invasive era. This review aims to discuss the currently available evidence regarding the efficacy and safety of intraureteral ICG instillation for ureters identification during colorectal surgery.

MATERIAL AND METHODS

Review registration

This study was reported in line with PRISMA 2020 guidelines^[2]. Accordingly, this study was deemed exempt by our Institutional Review Board.

Search strategy and databases searched

A systematic search of PubMed and Scopus databases was undertaken through May 2022 by the first author (Z.G). The terms “ICG”, “indocyanine green”, “indocyanine”, “fluorescence”, “colorectal”, “colon”, “rectal”, “pelvic”, “ureter”, “ureteral”, “ureteric” and “urinary” combined with Boolean operators AND/OR to detect all available published studies related to the use of ICG for intraoperative ureter identification during colorectal surgery.

After eliminating duplicate studies, two authors (Z.G.) and (S.D.W.) independently screened the abstract list generated by the above search for potentially relevant studies. A full-text evaluation of the selected studies was undertaken for completeness and eligibility of reported data, based on our exclusion criteria.

Selection criteria

Studies deemed eligible for inclusion had to fulfill the following PICO criteria:

P (patients): adult patients undergoing colorectal surgery.

I (intervention): intraoperative ureter identification using indocyanine green (ICG) imaging.

C (comparator): none.

O (outcome): efficacy (number of intraoperative ureteral injuries) and procedure-related complications.

We excluded studies reporting treatment of patients younger than 18 years, studies with unavailable full-text, reviews, editorials, and animal studies.

Assessment of study quality and bias risk

The ROBINS-1 tool^[3] was used to assess the risk of bias for all studies by two independent authors (Z.G. & S.D.W).

Outcomes

The primary outcome of this review was the efficacy of the ICG-guided intra-operative identification of ureters. Secondary outcomes included complications and adverse effects of this technology, along with operative times. The efficacy was assessed by the proportion of patients who suffered intraoperative ureteral injury despite the use of ICG ureteral imaging.

Data collection and analysis

Data of interest included the year and quality of the publication, number of patients, sex, efficacy of ICG-guided visualization, indication for surgery, type of surgery, previous operations, complications, duration surgery, and length of stay, among others. After a full-text evaluation of included studies, data were entered into Excel spreadsheets (Microsoft, Redmond, Washington, USA) and cross-checked by two authors (Z.G., S.D.W) for discrepancies.

Microsoft Excel was used to tabulate data. Cumulative analysis was performed, where possible. Categorical variables were extracted as numbers and reported as proportions.

RESULTS

Seven studies^[4-10], published between 2020 and 2022, that included 142 patients were identified. **Figure 1** shows the study selection using the PRISMA flowchart. Three of the included studies were undertaken in the USA, two in Japan, and two in India [Table 1]. All studies were retrospective. Females represented almost 43% of the study population. The most common surgical indications were cancer in 58 patients (41%) and diverticular disease in 52 patients (36.6%). Most patients underwent robotic surgery (70%), while 30% had laparoscopic surgery. Only one patient suffered intraoperative ureteral injury despite the use of the ICG adjunct, while adverse effects were reported in 10% of the study population (14 patients). Etiology and type of surgery are demonstrated in Table 2. Reported adverse effects included mainly transient hematuria, as expected after ureteral catheterization [Table 3]. Four of the included studies reported data on the time needed for ureteral catheterization and ICG instillation, and the median duration was 12.8 minutes.

White *et al.* reported in 16 patients who underwent complex robotic-assisted colorectal surgery that the instillation of ICG into the ureters with cystoscopy helped in safe and efficient ureter visualization^[5]. ICG was administered through ureteral catheters. Intraureteral ICG was subsequently detected using near-infrared laser fluorescence technology (Firefly®).

This preliminary report was followed by similar reports by Ryu *et al.*, Kanabur *et al.*, and Mandovra *et al.*, using the same technique for applying the intraureteral ICG dye with the same promising results^[4,7,8].

In 2022, Soriano *et al.* published a modification of this technique: ICG injection into the ureters for fluorescent without placing a ureteral catheter^[10]. This procedure without the placement of indwelling

Table 1. Characteristics of the included studies and patients' demographics

Study	Country	Type of study	Number of patients	Females(n)	ICG details	Ureteral stents
White <i>et al.</i> , 2020 ^[5]	USA	Prospective cohort study	15	10	5 mL of 2.5 mg/mL ICG in each ureter	Yes (Bilateral)
Ryu <i>et al.</i> , 2020 ^[8]	Japan	Retrospective cohort study	11	7	N/A	Yes (Bilateral)
Kanabur <i>et al.</i> , 2020 ^[4]	USA	Retrospective case series	5	0	5 mL of 2.5 mg/mL ICG in each ureter	Yes (Bilateral)
Mandovra <i>et al.</i> , 2020 ^[7]	India	Retrospective cohort study	20	N/A	5-mg diluted in 2 mL of distilled water, flushed by 10ml of water in each ureter	Bilateral ureteric cannulation with catheter tip (Not indwelling)
Soriano <i>et al.</i> , 2022 ^[10]	USA	Retrospective cohort study	83	43	5 mL of ICG followed by 5 mL of saline in each ureter	Bilateral ureteric cannulation with catheter tip (Not indwelling)
Hamada <i>et al.</i> , 2022 ^[6]	Japan	Retrospective case series	6	N/A	N/A	Yes (Bilateral)
Satish <i>et al.</i> , 2022 ^[9]	India	Retrospective case series	2	1	2.5 mg (1 mL) of ICG dye diluted with 4 mL distilled water	Yes (Bilateral)

N/A: Not available; ICG: indocyanine green.

Table 2. Indication and type of surgery

Study	Etiology	Preoperative radiation	Type of surgery
White <i>et al.</i> , 2020 ^[5]	Diverticulitis (7) Endometriosis (4) Cancer (3) IBD (1)	2	Robotic-assisted sigmoidectomy (9) Robotic-assisted low anterior resection (4) Robotic-assisted revision of J-pouch (2) Robotic-assisted left hemicolectomy (1)
Ryu <i>et al.</i> , 2020 ^[8]	Rectal cancer (11) Anal cancer (1) Rectal cancer recurrence (2)	5	Laparoscopic low anterior resection (4) Hartmann's reversal (2) APR (5) Pelvic exenteration (1)
Kanabur <i>et al.</i> , 2020 ^[4]	Colorectal cancer (3) Colovesical fistula (1) Diverticular disease (1)	N/A	N/A
Mandovra <i>et al.</i> , 2020 ^[7]	N/A	N/A	Laparoscopic ventral mesh rectopexy (8) Laparoscopic posterior rectopexy (1) Laparoscopic LAR (6) Laparoscopic sigmoid colectomy (2) Laparoscopic right colectomy (2) Laparoscopic total colectomy (1)
Soriano <i>et al.</i> , 2022 ^[10]	Diverticulitis (43) Cancer (30) IBD (9) Chronic constipation (1)	14	Robotic left colectomy (1) Sigmoidectomy (46) LAR (24) APR (12)
Hamada <i>et al.</i> , 2022 ^[6]	Cancer (6)	N/A	Laparoscopic LAR + seminal vesicle resection (1) Tumor extirpation + Hartmann's reversal (1) Posterior PE (1) APE with coccygectomy (1) Tumor extirpation with nephroureterectomy (1) Pelvic exenteration (1)
Satish <i>et al.</i> , 2022 ^[9]	Cancer (2)	1	Laparoscopic LAR and laparoscopic Hartmann's

N/A: Not available; IBD: inflammatory bowel disease; APR: abdominoperineal resection; LAR: low anterior resection.

catheters was four times faster than the conventional method. Additionally, transient hematuria was seen in 50% (10/20 patients) of cases that had stent placement *versus* 3% (2/63) in the simple injection group ($P < 0.001$). They reported one ureteral injury that was identified intraoperatively and was addressed with

Table 3. Injuries and complications

Study	Events of injury	Number of adverse effects	Type of adverse effects
White et al., 2020 ^[5]	0	1	Prostate Bleeding
Ryu et al., 2020 ^[8]	0	0	0
Kanabur et al., 2020 ^[4]	0	0	0
Mandovra et al., 2020 ^[7]	0	0	0
Soriano et al., 2022 ^[10]	1	12	Transient hematuria
Hamada et al., 2022 ^[6]	0	1	Ureteral stenosis
Satish et al., 2022 ^[9]	0	0	0

PRISMA 2020 flow diagram for new systematic reviews which included searches of databases and registers only

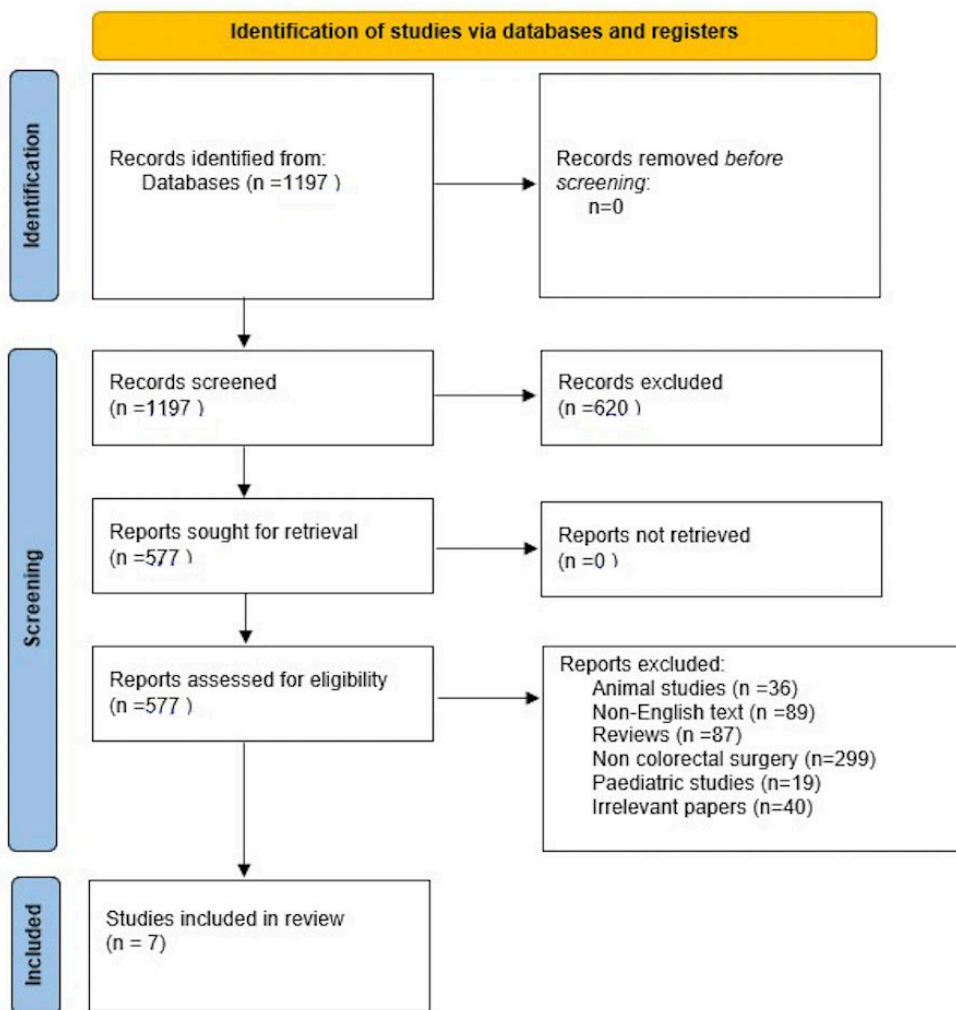

Figure 1. Prisma Flowchart of the included studies.

left ureteroureterostomy and insertion of an indwelling double J-stent. The authors concluded that injecting ICG without catheterizing the ureters is a reliable, safe, and less time-consuming method compared to ureteral visualization with ICG by indwelling ureteric catheter ICG injection.

Finally, Satish *et al.*, along with Hamada *et al.*, reported also in 2022 another six cases in total of successful intraoperative identification of the ureters using ICG technology in complicated colorectal surgery without any adverse effects^[6,9].

Assessment of risk of bias

All of the studies were assessed as high risk for bias according to the ROBINS-I tool [Table 4].

DISCUSSION

Abdominal and pelvic operations can be complicated by ureteral injury in up to 10% of cases^[1]. Ureteral injury can be caused by either ligation, division, devascularization, thermal injury or laceration^[11]. Ureteral injuries can be quite devastating, raising treatment costs and morbidity and with long sequelae of adverse events while trying to repair the initial damage. Unfortunately, 50%-70% of these injuries remain undiagnosed during the index surgery and are found later in the postoperative course, complicating treatment and subjecting the patient to additional invasive procedures^[1]. Obesity, extensive inflammation or locally advanced malignancies further increase the possibility of ureteral injury. Several methods have been developed over time for intraoperative ureteral identification.

Conventional ureteral stents

Traditionally, one of the tools in the surgical armamentarium for identifying the ureter intraoperatively has been the preoperative or intraoperative insertion of endoluminal stents that allows facilitates identification with the assistance of haptic feedback. Cystoscopic insertion of ureteral stents is a standard procedure used as an adjunct to intraoperatively identify the ureters and to aid in the avoidance of injuries^[12]. Furthermore, prophylactic stent insertion helps in the prompt intraoperative identification of a ureteral injury, rather than delayed postoperative recognition. Conversely, ureteral catheters can be associated with longer operative times, increased costs and possible adverse events such as ureteral injury, acute kidney injury, and infectious complications^[13]. A recent meta-analysis by Hird *et al.*, including 98,507 patients from nine retrospective cohort studies, did not demonstrate a significant difference in the number of events of ureteral injury among patients who underwent prophylactic stent insertion compared to those individuals in whom stents were not inserted^[14]. However, the studies included in this meta-analysis were retrospective and non-randomized. Thus, there is a high risk of confounding bias due to patient selection for stent insertion according to the indication and complexity of each case. In other words, patients at higher risk for ureteral injury may have undergone stent placement more often than patients in whom surgery is deemed less uncomplicated. To date, no randomized-control studies have been published on the prophylactic insertion of ureteral stents in colorectal surgery.

Lighted ureteral stents

With the evolution of minimally invasive surgery, the tactile feedback provided by the stents was removed. Therefore, lighted stents started to be explored to overcome this issue. In a recent systematic review by Mazzarella *et al.*, 3/743 (0.4%) patients had intraoperative ureteral injuries, and the authors concluded that placement of lighted ureteral stents (LUS) helps to intraoperatively safeguard and identify the ureteral injury^[15]. In the same study, the authors also reported hematuria in 97.6% of patients, but it was spontaneously resolved. The authors noted that the transient hematuria was due to the preoperative placement of LUS. Despite the initial enthusiasm, lighted stents are still an interventional procedure bearing the same risks as conventional stents, such as longer operative times, increased costs and possible adverse events such as ureteral injury, acute kidney injury, and infectious complications. Furthermore, they may potentially introduce additional risks, with reports of external burns to patients and surgical drape burns^[4]. Furthermore, they are not easily available.

Table 4. ROBINS-I assessment of bias

Included studies	Bias due to confounding	Bias in selection of participants in the study	Bias in classification of intervention	Bias due to deviation from the intended intervention	Bias due to missing data	Bias in measurement of outcomes	Bias in selection of the reported result	Overall risk
White et al., 2020 ^[5]	Moderate	High	Low	Low	Low	Low	Moderate	High
Ryu et al., 2020 ^[8]	Moderate	High	Low	Low	Low	Low	Moderate	High
Kanabur et al., 2020 ^[4]	Moderate	High	Low	Low	Low	Low	Moderate	High
Mandovra et al., 2020 ^[7]	Moderate	High	Low	Low	Low	Low	Moderate	High
Soriano et al., 2022 ^[10]	Moderate	High	Low	Low	Low	Low	Moderate	High
Hamada et al., 2022 ^[6]	Moderate	High	Low	Low	Low	Low	Moderate	High
Satish et al., 2022 ^[9]	Moderate	High	Low	Low	Low	Low	Moderate	High

Methylene Blue

Methylene blue is a dye that has been used in humans during surgery for localization procedures with a good proven safety profile. This dye has near-infrared fluorescent properties that were discovered nearly 10 years ago^[16]. Methylene blue, safe to administer intravenously, is excreted through the kidneys and is concentrated in urine^[17,18]. Methylene blue can be excited at 668 nm and emits light in the near-infrared region^[18]. Since methylene blue is mainly excreted through the kidneys, urine becomes near-infrared fluorescent after a single intravenous dose, permitting real-time ureteral visualization^[19]. The main advantage of this technique is that no ureteral catheterization is necessary, minimizing potential infectious and traumatic complications. However, this dye, although safe to use in low doses (< 2 mg/kg), can cause severe adverse effects, including anaphylaxis, methemoglobinemia, or hemolysis, in patients with G6PD deficiency^[19]. In addition, intravenous administration of methylene blue creates an artificial decrease in oxygen saturation when measured by pulse oximetry, and this effect can be continued for several minutes. Methylene blue is excreted by the kidneys; therefore, its use is limited by the status of renal function in each patient. An additional limitation is that it is restricted to patients who can convert methylene blue into non-fluorescing leucomethylene blue, caused by the reduction and/or acidity of the environment^[18].

Indocyanine Green (ICG) Imaging

ICG fluorescence imaging was introduced into minimal invasive surgery (MIS) to provide surgeons with a better view and anatomical information intraoperatively^[20-25]. In colorectal surgery, in particular, this has been used to provide information regarding bowel perfusion, aimed at reducing anastomotic leaks^[26]. ICG is intravenously administered, with no adverse effects except for possible allergy to the dye. The dye is then present in bile (aiding in the biliary system visualization), vessels and lymph nodes. ICG is excreted by bile when intravenously administered intravenously, so for the ureters to be visualized, cystoscopy-guided ICG instillation must be performed. This dye has the unique property of binding to and staining the proteins of the ureteral epithelium for the entire procedure (although reversibly)^[27,28].

Based on the results of our review, ICG is a safe way of intraoperative ureter visualization that overcomes the possible side effects of methylene blue administration. Nevertheless, this technique still requires cystoscopy and intraureteral dye instillation, raising the risk for infectious complications and ureteral injury. Furthermore, this increases operative times and costs.

Experimental dyes

- IRDye CW800

Three studies report results on CW800-CA^[29-31] and one reports on CW800-BK^[32]. These two dyes were intravenously injected into pigs. All doses were below the results from initial toxicology reports^[26]. Ureters were visualized within 10 min after administration and remained visible for 120 min. In three other studies, ureters could be visualized at any dose^[22,24,25]. IRDye CW800 is currently being studied in several ongoing phase II studies. Safety, efficacy and dosing of CW800-BK for ureter visualization and identification are being studied in two ongoing trials (NCT03387410, NCT03106038).

- ZW800-1

Another experimental dye, cRGD-ZW800-1, was tested in rats^[33]. This dye is metabolized by the kidneys. Low dosages of this experimental dye were used intravenously in rats. One animal study reports ureter visualization in rats using cRGD-ZW800-1^[33]. The ureters were visualized 10 minutes after injection and remained visible for 8 hours. No adverse effects have been reported in doses up to 5.0 mg/kg in rats^[34]. Currently, there is one ongoing clinical study regarding the use of ZW800-1 for ureter identification (2017-001954-32).

- Liposomal ICG

This chemical form of ICG increases its clearance by the kidneys, enabling ureter visualization without intraureteral instillation. Two animal studies reported the use of liposomal ICG for ureter visualization^[35,36]. Toxicity levels are not available for liposomal ICG per se, but for each component of this composite dye. No ongoing clinical trials have been identified.

- UreterGlow and sodium fluorescein

We previously reported two other new near-infrared fluorescent dyes: UreterGlow^[37], which can be injected systemically but is excreted primarily through the renal system, and sodium fluorescein^[38], which is already used in ophthalmology and intravenous angiography. As previously mentioned, both dyes are mainly excreted via the renal system. Ureters were visible with NIR fluorescence camera when using UreterGlow and at 530 nm wavelength mode when using sodium fluorescein. In rats, after sodium fluorescein intravenous infusion, fluorescence visualization of the ureters was noted 5-10 min following kidney visualization^[38]. UreterGlow was injected intravenously into Yorkshire pigs, and peristalsis of the ureter could be immediately observed. The most peripheral part of the ureter could be visualized under NIR 60 min after initial injection and remained visible for > 2 h^[37].

- Other new dyes

There are some reports on other dyes, but they include only scarce data and lack toxicity levels, and only in animal studies^[39-41].

LIMITATIONS

Our study has several limitations. First, the studies included were not comparative. In addition, we have to acknowledge possible selection bias, as usually intraoperative ureter visualization may have been preferentially used in complicated cases. Although the studies assessed the time needed for stent placement and ICG instillation, they did not take into account the time potentially saved with the direct ureter visualization in complicated cases. Furthermore, all studies were deemed as high risk of bias according to the ROBINS-I tool, thus lowering the evidence provided by our study. According to our assessment, the results of our study may be biased and caution is needed in making judgments about the efficacy of intraoperative ureter visualization with the use of ICG. Finally, only one study compared patients with both stent placement and ICG instillation *versus* simple ICG instillation. All others reported results on patients with simultaneous ureteral stent placement and intraureteral ICG infusion, increasing the heterogeneity of the reported results.

CONCLUSION

Intraoperative visualization of ureters using ICG in MIS colorectal surgery is safe and effective, according to the results of this study. However, this technique still bears the potential disadvantages of ureteral catheterization. Research is focusing on future dyes combining the ICG properties with renal excretion to minimize the need for stents. Further comparative studies are needed prior to more widespread adoption.

DECLARATIONS

Authors' contributions

Made substantial contributions to the conception and design of the study and performed data analysis and interpretation: Wexner SD, Garoufalia Z

Performed data acquisition, as well as providing administrative, technical, and material support Wexner SD, Garoufalia Z

Availability of data and materials

Not applicable.

Financial support and sponsorship

None.

Conflicts of interest

Wexner SD receives royalties for intellectual property from Medtronic, Intuitive and Karl Storz Endoscopy and receives consulting fees for consulting from Medtronic, Intuitive, and Stryker.

Ethical approval and consent to participate

Not applicable.

Consent for publication

Not applicable.

Copyright

© The Author(s) 2022.

REFERENCES

1. Burks FN, Santucci RA. Management of iatrogenic ureteral injury. *Ther Adv Urol* 2014;6:115-24. DOI PubMed PMC
2. Page MJ, McKenzie JE, Bossuyt PM, et al. The PRISMA 2020 statement: an updated guideline for reporting systematic reviews. *PLoS Med* 2021;18:e1003583. DOI PubMed PMC
3. Sterne JA, Hernán MA, Reeves BC, et al. ROBINS-I: a tool for assessing risk of bias in non-randomised studies of interventions. *BMJ* 2016;355:i4919. DOI PubMed PMC
4. Kanabur P, Chai C, Taylor J. Use of indocyanine green for intraoperative ureteral identification in nonurologic surgery. *JAMA Surg* 2020;155:520-1. DOI PubMed
5. White LA, Joseph JP, Yang DY, et al. Intraureteral indocyanine green augments ureteral identification and avoidance during complex robotic-assisted colorectal surgery. *Colorectal Dis* 2021;23:718-23. DOI PubMed
6. Hamada M, Matsumi Y, Sekimoto M, Kurokawa H, Kita M, Kinoshita H. Image navigation surgery with the fluorescent ureteral catheter of recurrent tumors in the pelvic cavity. *Dis Colon Rectum* 2022;65:e72-6. DOI PubMed
7. Mandovra P, Kalikar V, Patankar RV. Real-time visualization of ureters using indocyanine green during laparoscopic surgeries: can we make surgery safer? *Surg Innov* 2019;26:464-8. DOI PubMed
8. Ryu S, Hara K, Kitagawa T, et al. Fluorescence vessel and ureter navigation during laparoscopic lateral lymph node dissection. *Langenbecks Arch Surg* 2022;407:305-12. DOI PubMed
9. Satish V N V R, Acharya A, Ramachandran S, Narasimhan M, Ardhanari R. Fluorescent ureterography with indocyanine green in laparoscopic colorectal surgery: a safe method to prevent intraoperative ureteric injury. *J Minim Access Surg* 2022;18:320-3. DOI PubMed PMC
10. Soriano CR, Cheng RR, Corman JM, Moonka R, Simianu VV, Kaplan JA. Feasibility of injected indocyanine green for ureteral identification during robotic left-sided colorectal resections. *Am J Surg* 2022;223:14-20. DOI PubMed
11. Hughes ES, McDermott FT, Polglase AL, Johnson WR. Ureteric damage in surgery for cancer of the large bowel. *Dis Colon Rectum* 1984;27:293-5. DOI PubMed
12. Coakley KM, Kasten KR, Sims SM, Prasad T, Heniford BT, Davis BR. Prophylactic ureteral catheters for colectomy: a national surgical quality improvement program-based analysis. *Dis Colon Rectum* 2018;61:84-8. DOI PubMed
13. Hassinger TE, Mehaffey JH, Mullen MG, et al. Ureteral stents increase risk of postoperative acute kidney injury following colorectal surgery. *Surg Endosc* 2018;32:3342-8. DOI PubMed
14. Hird AE, Nica A, Coburn NG, Kulkarni GS, Nam RK, Gien LT. Does prophylactic ureteric stenting at the time of colorectal surgery reduce the risk of ureteric injury? *Colorectal Dis* 2021;23:1060-70. DOI PubMed
15. Mazzarella G, Muttillio EM, Picardi B, Rossi S, Rossi Del Monte S, Muttillio IA. Real-time intraoperative ureteral identification in minimally invasive colorectal surgery: a systematic review. *J Laparoendosc Adv Surg Tech A* 2022;32:627-33. DOI PubMed
16. Matsui A, Tanaka E, Choi HS, Kianzad V, Gioux S, Lomnes SJ, Frangioni JV. Real-time, near-infrared, fluorescence-guided identification of the ureters using methylene blue. *Surgery* 2010;148:78-86. DOI PubMed PMC
17. Stolik S, Delgado J, Pérez A, Anasagasti L. Measurement of the penetration depths of red and near infrared light in human “ex vivo” tissues. *J Photoch Photobiol B: Biology* 2000;57:90-3. DOI PubMed
18. Barnes TG, Hompes R, Birks J, et al. Methylene blue fluorescence of the ureter during colorectal surgery. *Surg Endosc* 2018;32:4036-43. DOI PubMed PMC
19. Peter C, Hongwan D, Küpfer A, Lauterburg BH. Pharmacokinetics and organ distribution of intravenous and oral methylene blue. *Eur J Clin Pharmacol* 2000;56:247-50. DOI PubMed
20. Schols RM, Connell NJ, Stassen LP. Near-infrared fluorescence imaging for real-time intraoperative anatomical guidance in minimally invasive surgery: a systematic review of the literature. *World J Surg* 2015;39:1069-79. DOI PubMed
21. Schaafsma BE, Mieog JS, Hutteman M, et al. The clinical use of indocyanine green as a near-infrared fluorescent contrast agent for image-guided oncologic surgery. *J Surg Oncol* 2011;104:323-32. DOI PubMed PMC
22. Schols RM, Bouvy ND, van Dam RM, Stassen LP. Advanced intraoperative imaging methods for laparoscopic anatomy navigation: an overview. *Surg Endosc* 2013;27:1851-9. DOI PubMed
23. Boni L, David G, Mangano A, et al. Clinical applications of indocyanine green (ICG) enhanced fluorescence in laparoscopic surgery. *Surg Endosc* 2015;29:2046-55. DOI PubMed PMC
24. Baiocchi GL, Diana M, Boni L. Indocyanine green-based fluorescence imaging in visceral and hepatobiliary and pancreatic surgery: state of the art and future directions. *World J Gastroenterol* 2018;24:2921-30. DOI PubMed PMC
25. Verbeek FP, Schaafsma BE, Tummers QR, et al. Optimization of near-infrared fluorescence cholangiography for open and laparoscopic surgery. *Surg Endosc* 2014;28:1076-82. DOI PubMed PMC
26. Blanco-Colino R, Espin-Basany E. Intraoperative use of ICG fluorescence imaging to reduce the risk of anastomotic leakage in colorectal surgery: a systematic review and meta-analysis. *Tech Coloproctol* 2018;22:15-23. DOI PubMed
27. Alander JT, Kaartinen I, Laakso A, et al. A review of indocyanine green fluorescent imaging in surgery. *Int J Biomed Imaging* 2012;2012:940585. DOI PubMed PMC
28. Frangioni JV. In vivo near-infrared fluorescence imaging. *Curr Opin Chem Biol* 2003;7:626-34. DOI PubMed
29. Schols RM, Lodewick TM, Bouvy ND, van Dam GM, Dejong CH, Stassen LP. Application of a new dye for near-infrared fluorescence laparoscopy of the ureters: demonstration in a pig model. *Dis Colon Rectum* 2014;57:407-11. DOI PubMed
30. Korb ML, Huh WK, Boone JD, et al. Laparoscopic fluorescent visualization of the ureter with intravenous IRDye800CW. *J Minim*

Invasive Gynecol 2015;22:799-806. DOI PubMed PMC

31. Al-Taher M, van den Bos J, Schols RM, Kubat B, Bouvy ND, Stassen LPS. evaluation of a novel dye for near-infrared fluorescence delineation of the ureters during laparoscopy. *BJS Open* 2018;2:254-61. DOI PubMed PMC
32. Marshall MV, Draney D, Sevick-Muraca EM, Olive DM. Single-dose intravenous toxicity study of IRDye 800CW in Sprague-Dawley rats. *Mol Imaging Biol* 2010;12:583-94. DOI PubMed PMC
33. Verbeek FP, van der Vorst JR, Tummers QR, et al. Near-infrared fluorescence imaging of both colorectal cancer and ureters using a low-dose integrin targeted probe. *Ann Surg Oncol* 2014;21 Suppl 4:S528-37. DOI PubMed PMC
34. Handgraaf HJM, Boonstra MC, Prevoo HAJM, et al. Real-time near-infrared fluorescence imaging using cRGD-ZW800-1 for intraoperative visualization of multiple cancer types. *Oncotarget* 2017;8:21054-66. DOI PubMed PMC
35. Portnoy E, Nizri E, Golenser J, Shmuel M, Magdassi S, Eyal S. Imaging the urinary pathways in mice by liposomal indocyanine green. *Nanomedicine* 2015;11:1057-64. DOI PubMed
36. Friedman-Levi Y, Larush L, Diana M, et al. Optimization of liposomal indocyanine green for imaging of the urinary pathways and a proof of concept in a pig model. *Surg Endosc* 2018;32:963-70. DOI PubMed
37. Dip FD, Nahmod M, Anzorena FS, et al. Novel technique for identification of ureters using sodium fluorescein. *Surg Endosc* 2014;28:2730-3. DOI PubMed
38. Mahalingam SM, Dip F, Castillo M, et al. Intraoperative ureter visualization using a novel near-infrared fluorescent dye. *Mol Pharm* 2018;15:3442-7. DOI PubMed
39. Meershoek P, KleinJan GH, van Oosterom MN, et al. Multispectral-fluorescence imaging as a tool to separate healthy from disease-related lymphatic anatomy during robot-assisted laparoscopy. *J Nucl Med* 2018;59:1757-60. DOI PubMed
40. Rowe CK, Franco FB, Barbosa JA, et al. A novel method of evaluating ureteropelvic junction obstruction: dynamic near infrared fluorescence imaging compared to standard modalities to assess urinary obstruction in a swine model. *J Urol* 2012;188:1978-85. DOI PubMed
41. Cha J, Nani RR, Luciano MP, et al. A chemically stable fluorescent marker of the ureter. *Bioorg Med Chem Lett* 2018;28:2741-5. DOI PubMed PMC